**VASKULA FATHIMA** 24/07/2024 10:56:55

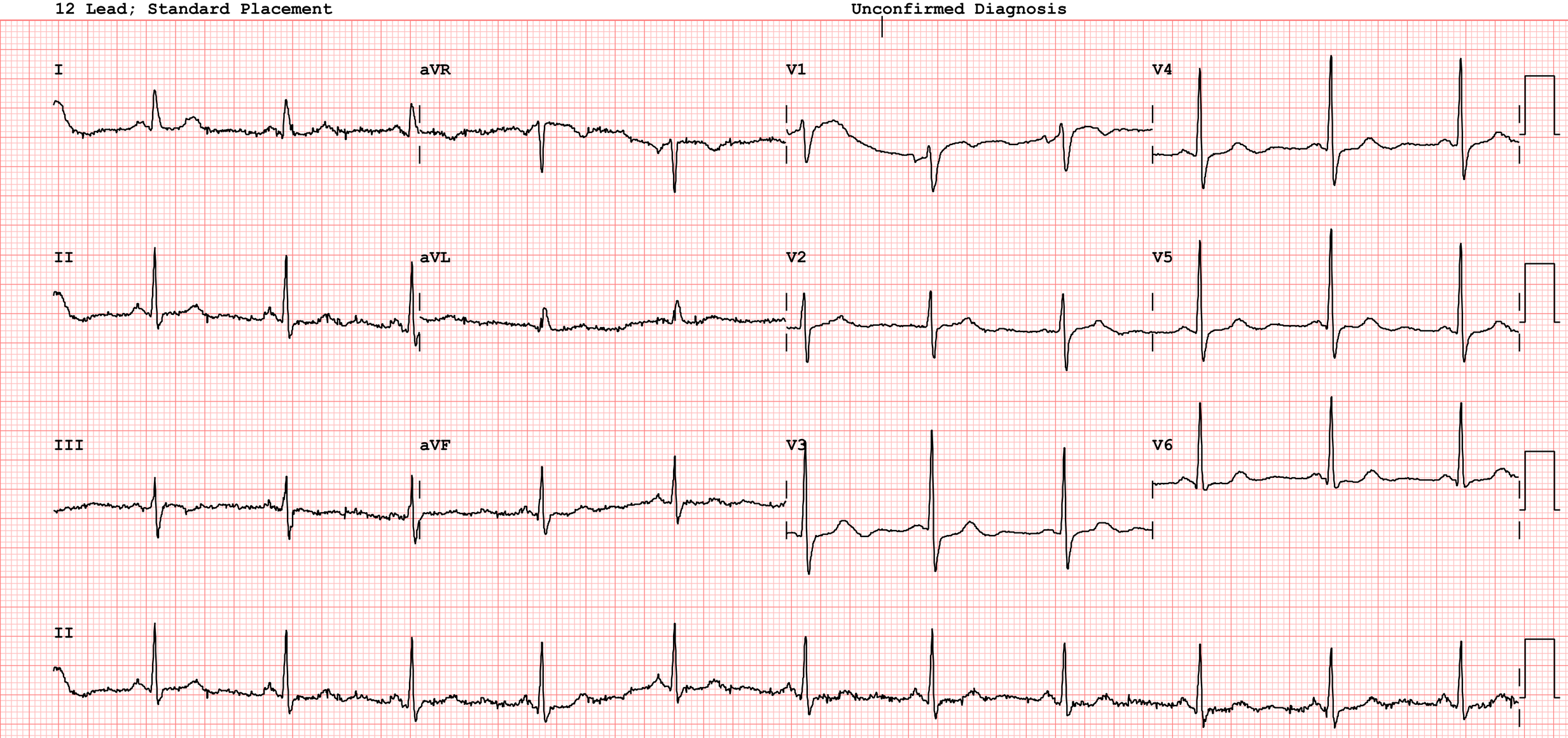
54 Years Female SRINIVASA HEART CENTRE,HNK,WGL.

| | | |
|---|---|---|
| Rate | 67 | . SINUS RHYTHM.....normal P axis, V-rate 50- 99 |
| RR | 896 | . LAE, CONSIDER BIATRIAL ENLARGEMENT.....P>80mS <-.15mV V1&>.25mV limb lds |
| PR | 140 | . BORDERLINE REPOLARIZATION ABNORMALITY.....ST dep & abnormal T |
| QRSD | 101 | . MINIMAL ST ELEVATION, LATERAL LEADS.....ST >0.06mV, I aVL V5 V6 |
| QT | 377 | . BASELINE WANDER IN LEAD(S) V2,V3,V4,V6 |
| QTcB | 398 | |
| QTcF | 391 | |
| --AXIS-- | | |
| P | 44 | |
| QRS | 25 | |
| T | 30 | |

- ABNORMAL ECG -

12 Lead; Standard Placement

Unconfirmed Diagnosis




Device: Speed: 25 mm/sec Limb: 10 mm/mV Chest: 10.0 mm/mV F 60~ 0.15-150 Hz 100B CL P?